大腸疾患・検査

3D Colonograph

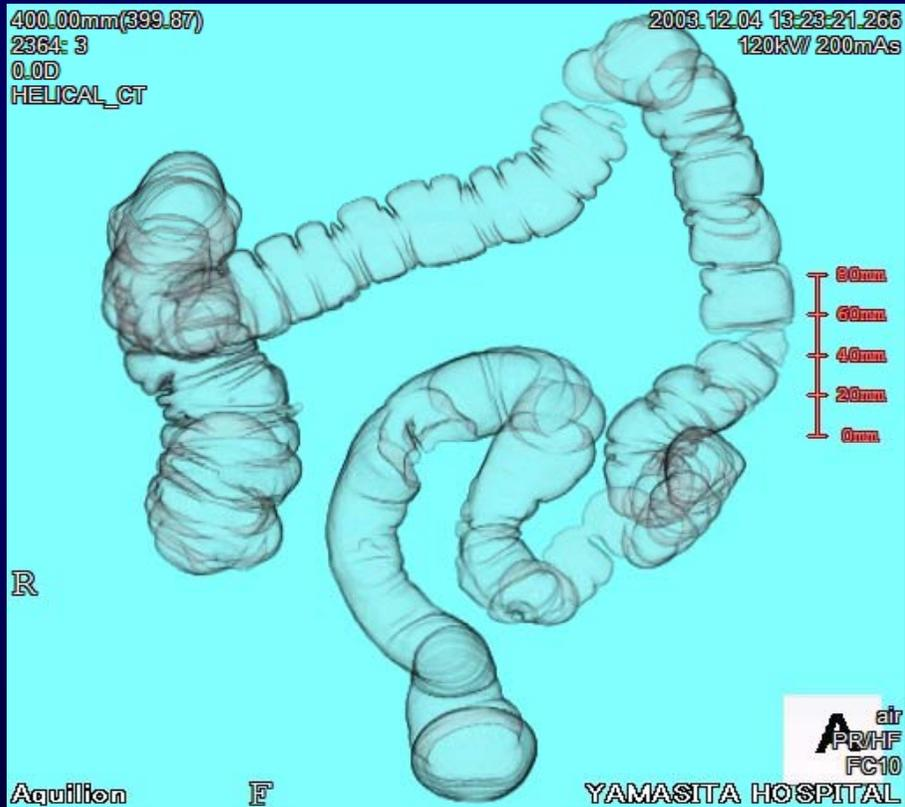

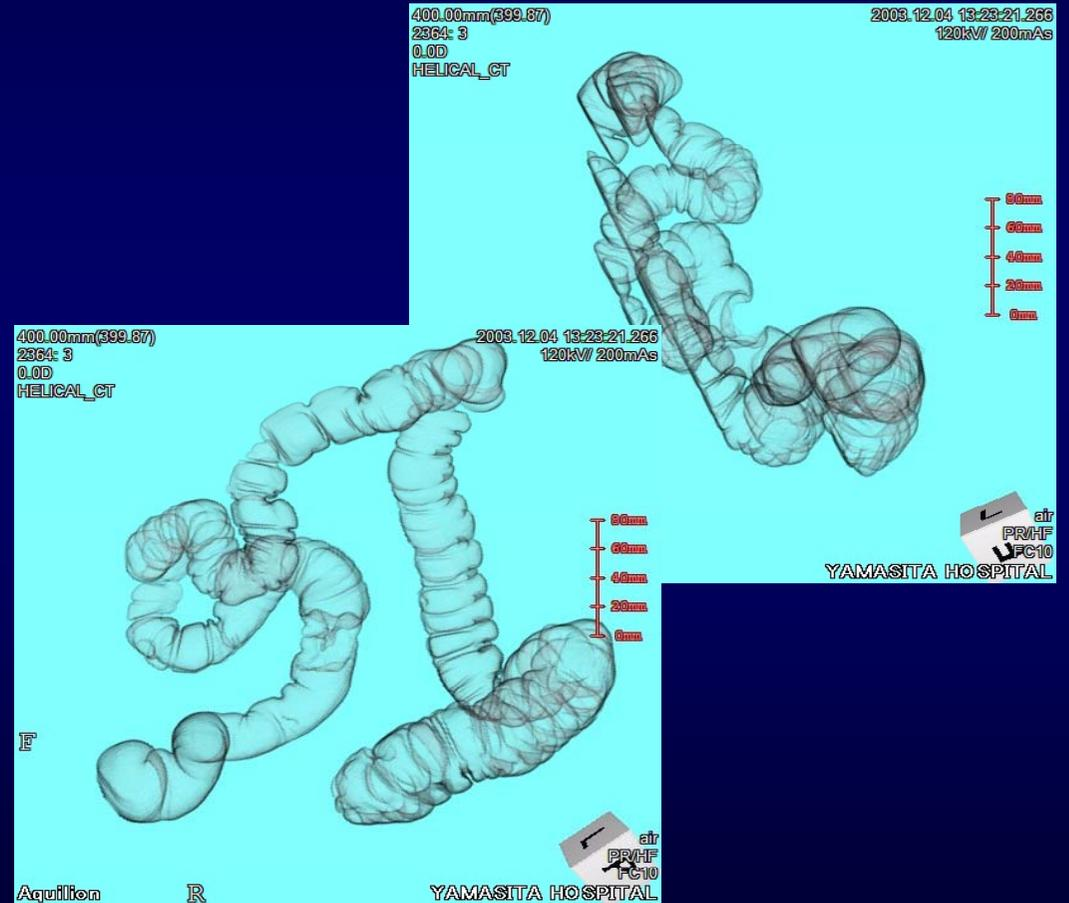

任意の方向から、観察可能です。

MPR 像

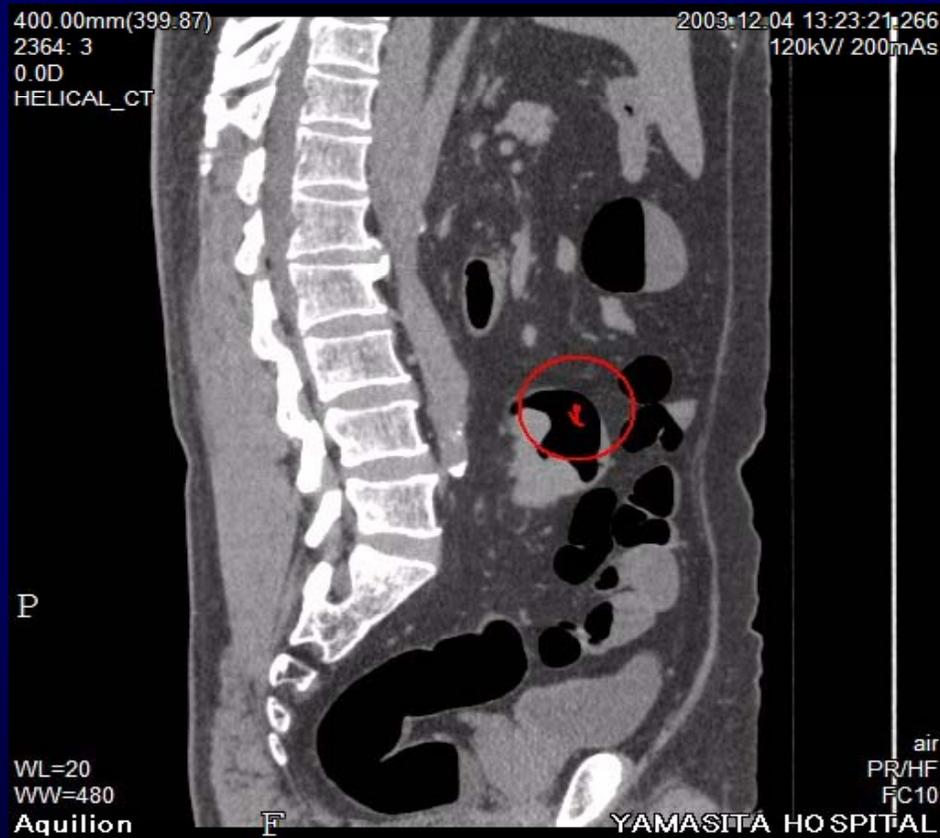

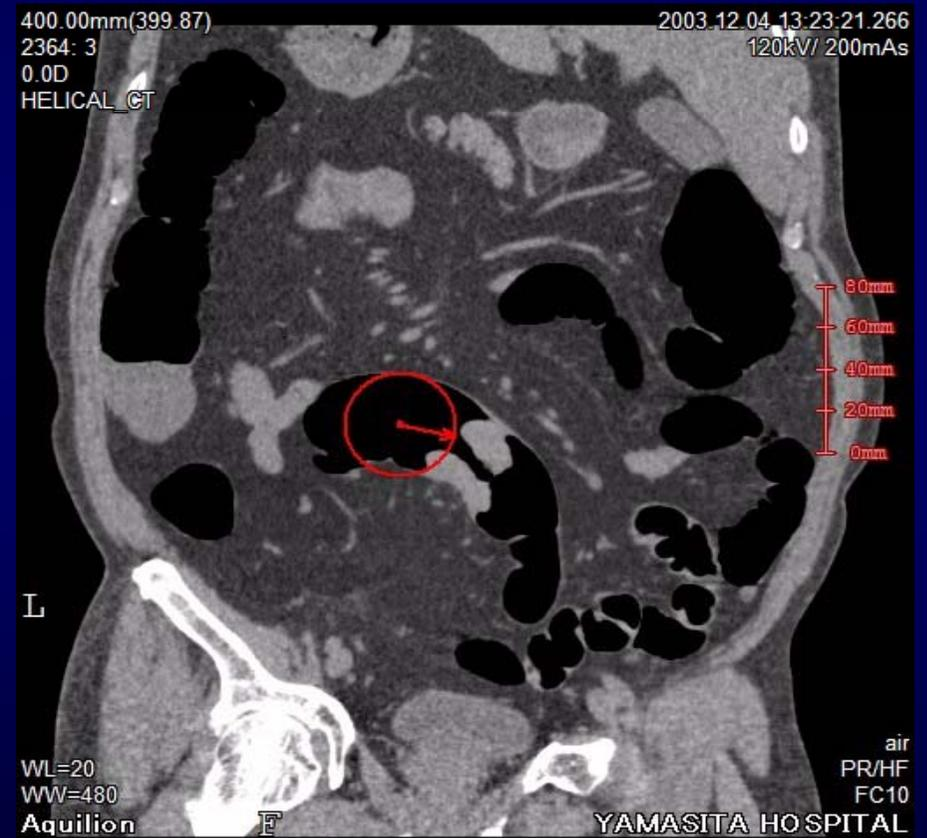

Virtual Colonoscopy



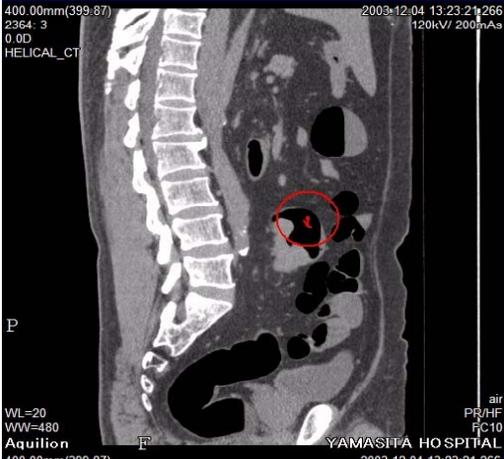

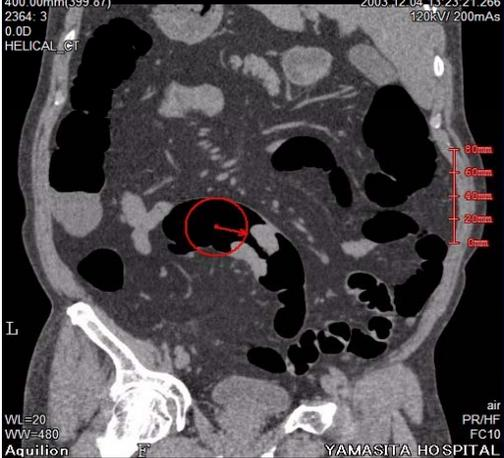

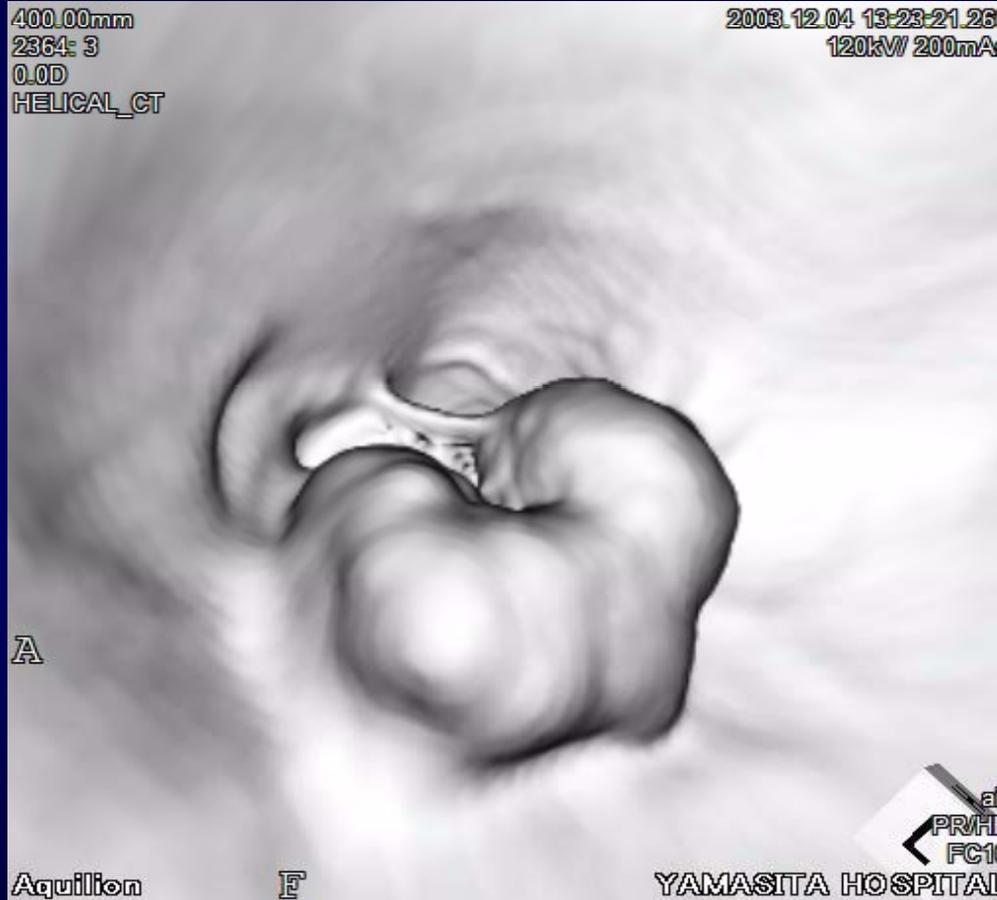

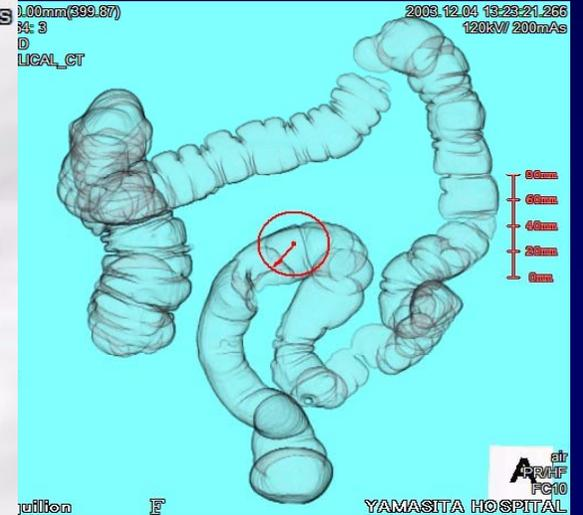

観察部位をナビゲートしながら、内腔を観察

症例



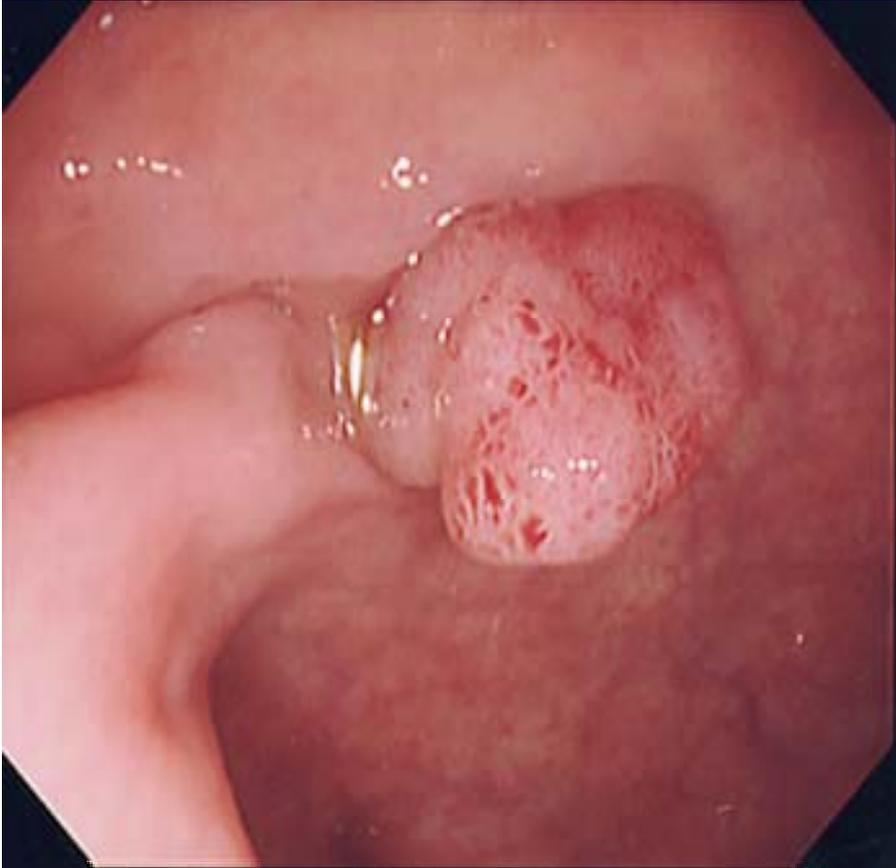

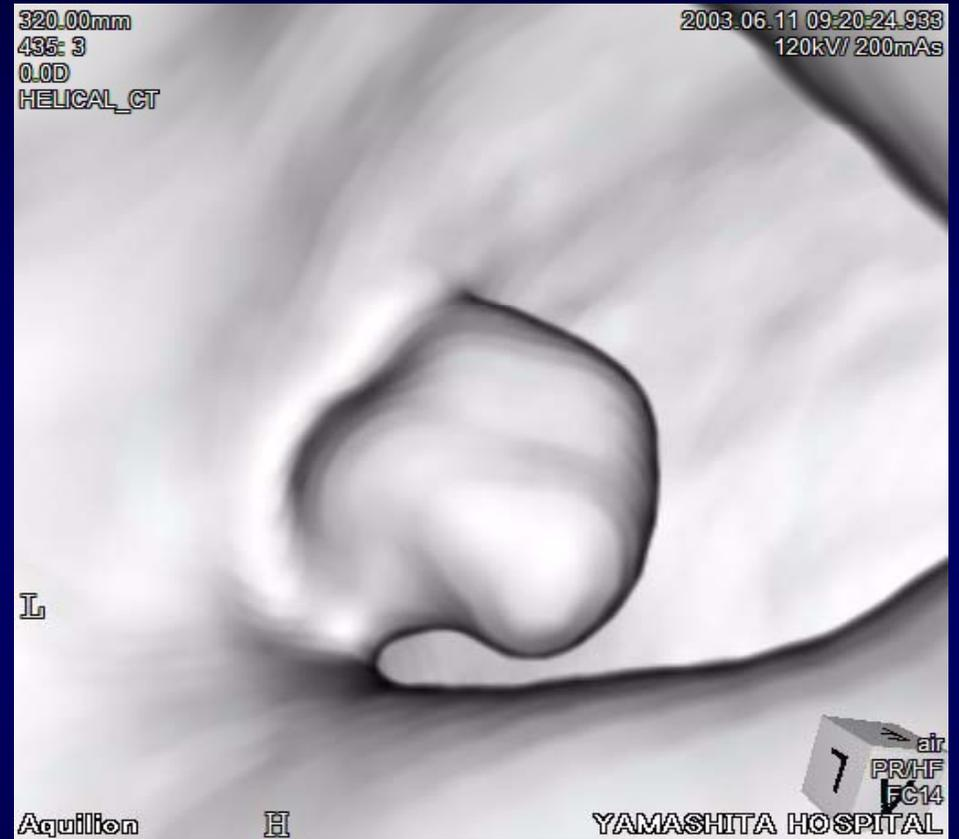

S状結腸 I sp 型 (11mm) のポリープ
(tubular adenoma) Polypectomy 施行

症例



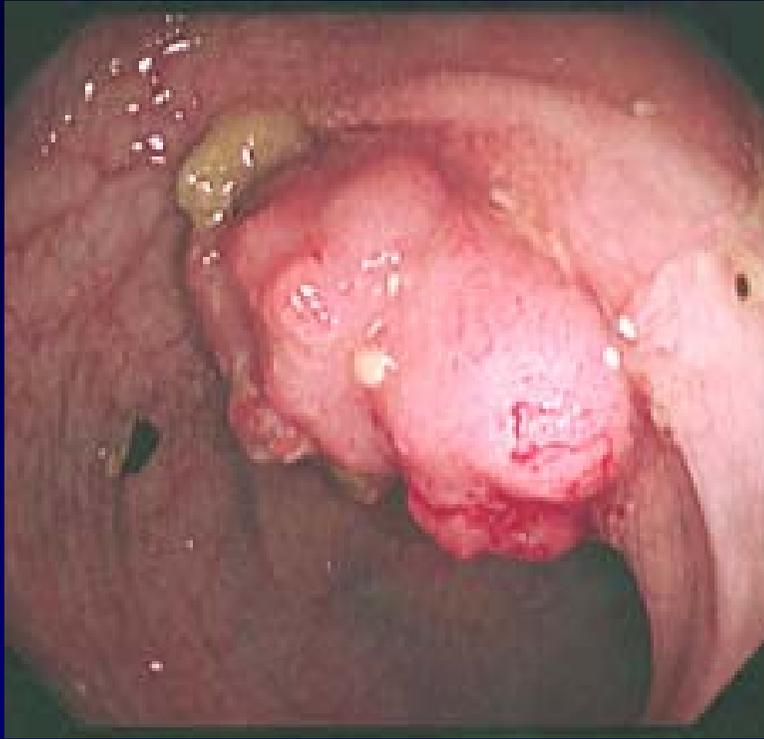

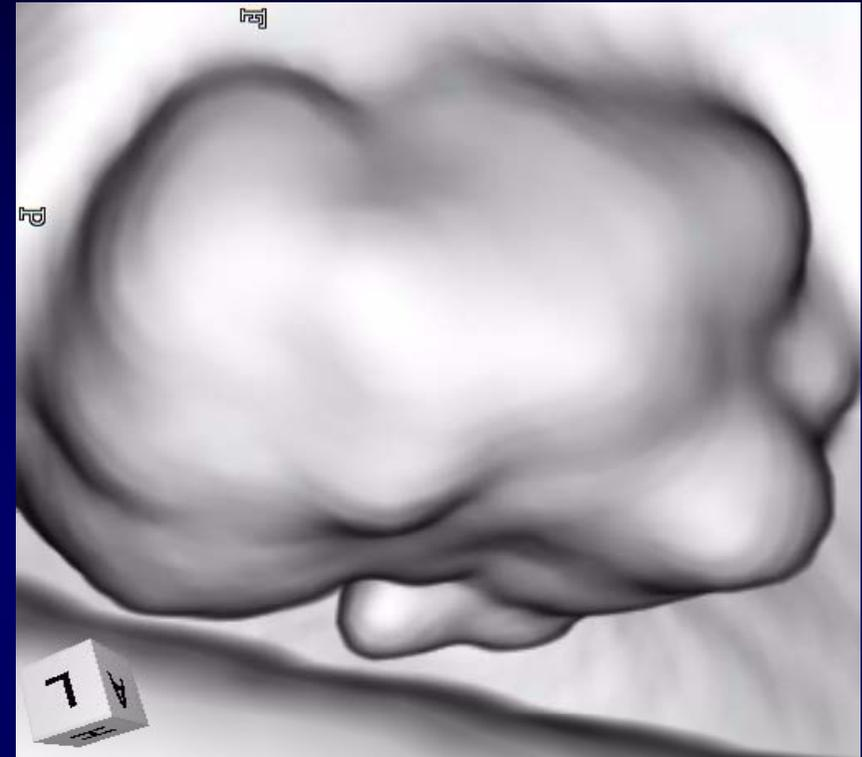

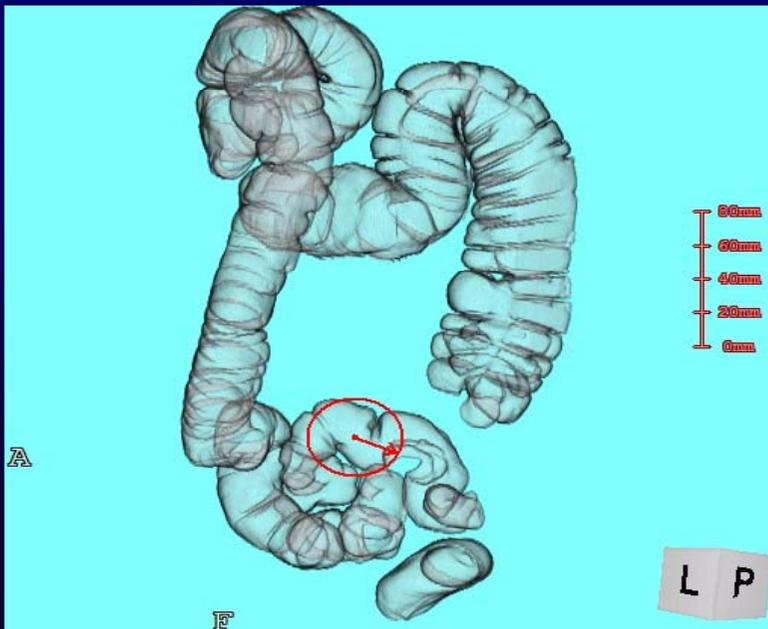

S状結腸 2型進行癌
腹腔鏡下切除術施行

症例



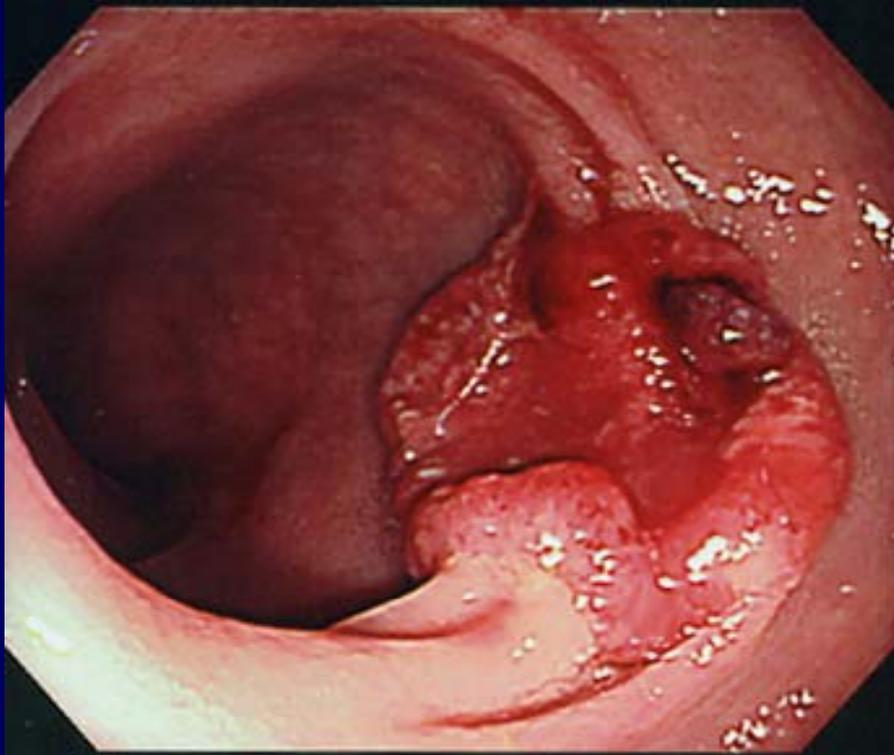

S状結腸 2型進行癌
腹腔鏡腹腔鏡下低位前方切除術
20 x 15 mm 進達度 MP